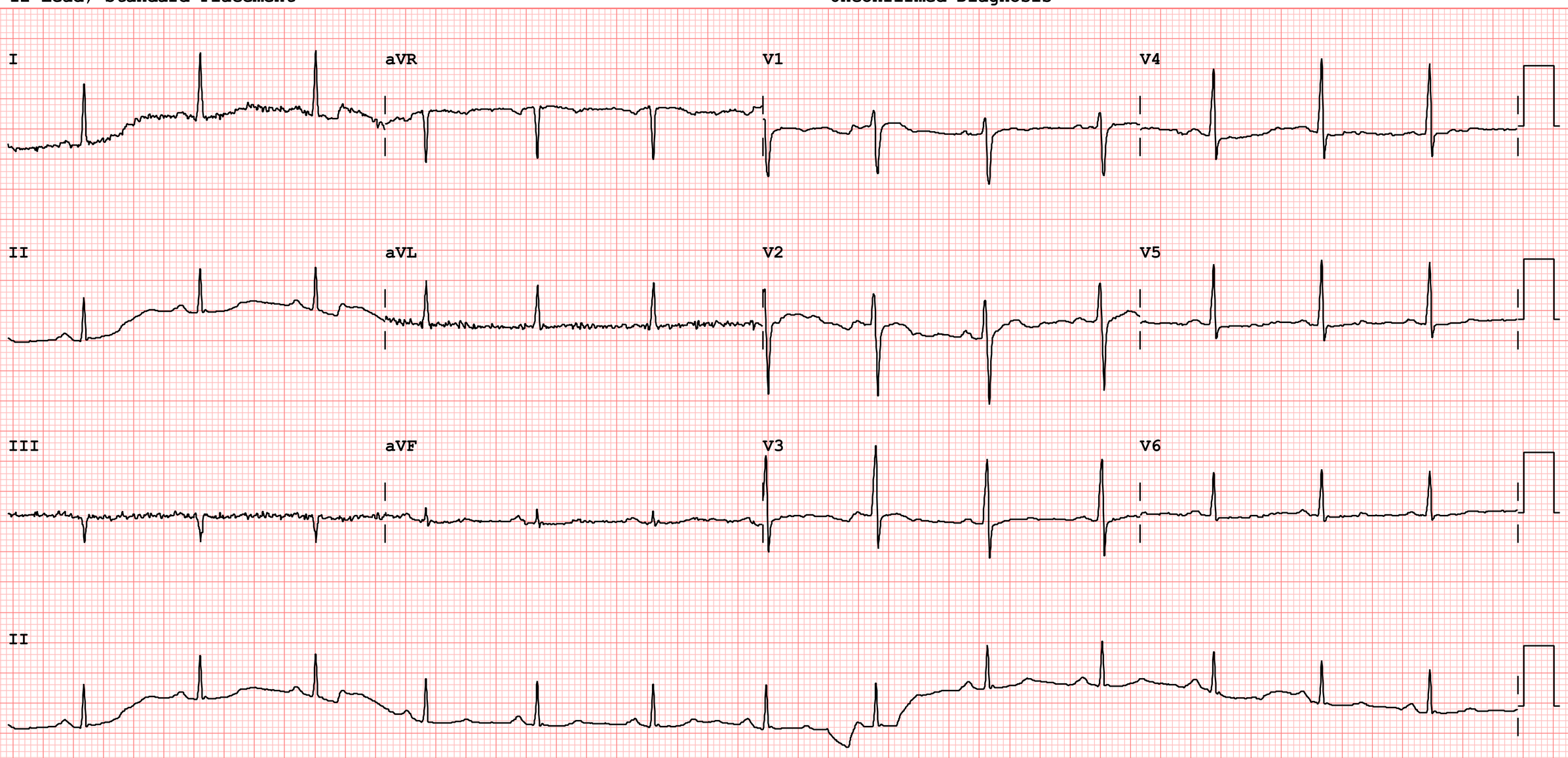
BINDHUMADHAVI 20/12/2024 10:58:50

50 Years Female SRINIVASA HEART CENTRE,HNK,WGL.

Rate	81	. SINUS RHYTHM	normal P axis, V-rate 50- 99
RR	741	. BORDERLINE T ABNORMALITIES, ANTERIOR LEADS	T flat or neg, V2-V4
PR	152	. BORDERLINE PROLONGED QT INTERVAL	QTc >485mS
QRSD	79	. BASELINE WANDER IN LEAD(S) II,V4	
QT	425		
QTcB	494		
QTcF	470		
--AXIS--			
P	53		
QRS	7		
T	48		

- BORDERLINE ECG -

12 Lead; Standard Placement Unconfirmed Diagnosis



Device: Speed: 25 mm/sec Limb: 10 mm/mV Chest: 10.0 mm/mV F 60~ 0.15-150 Hz 100B CL P?